Ferras Zeni, MD) Foot & Ankle Orthopedic Surgeon / Limb Lengthening & Deformity Correction

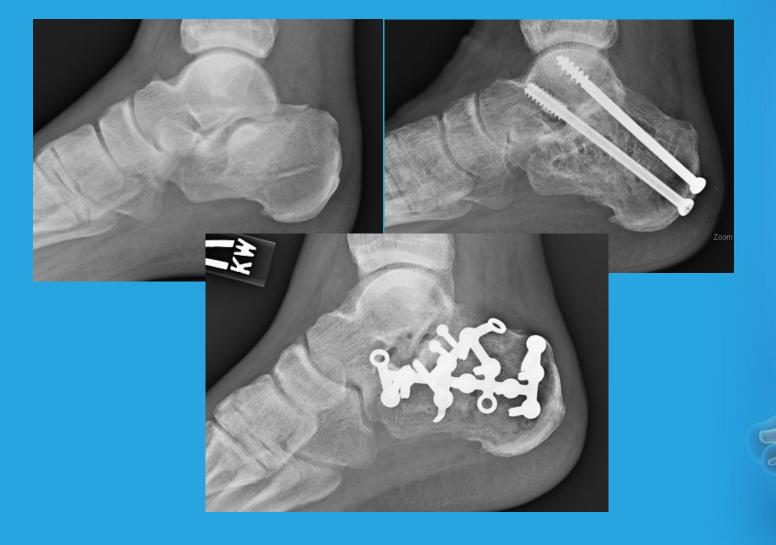

Displaced calcaneus fracture requiring plate and screw fixation. Despite restoring proper alignment, pain and stiffness persisted. Patient required fusion of the subtalar joint (joint below the ankle joint).